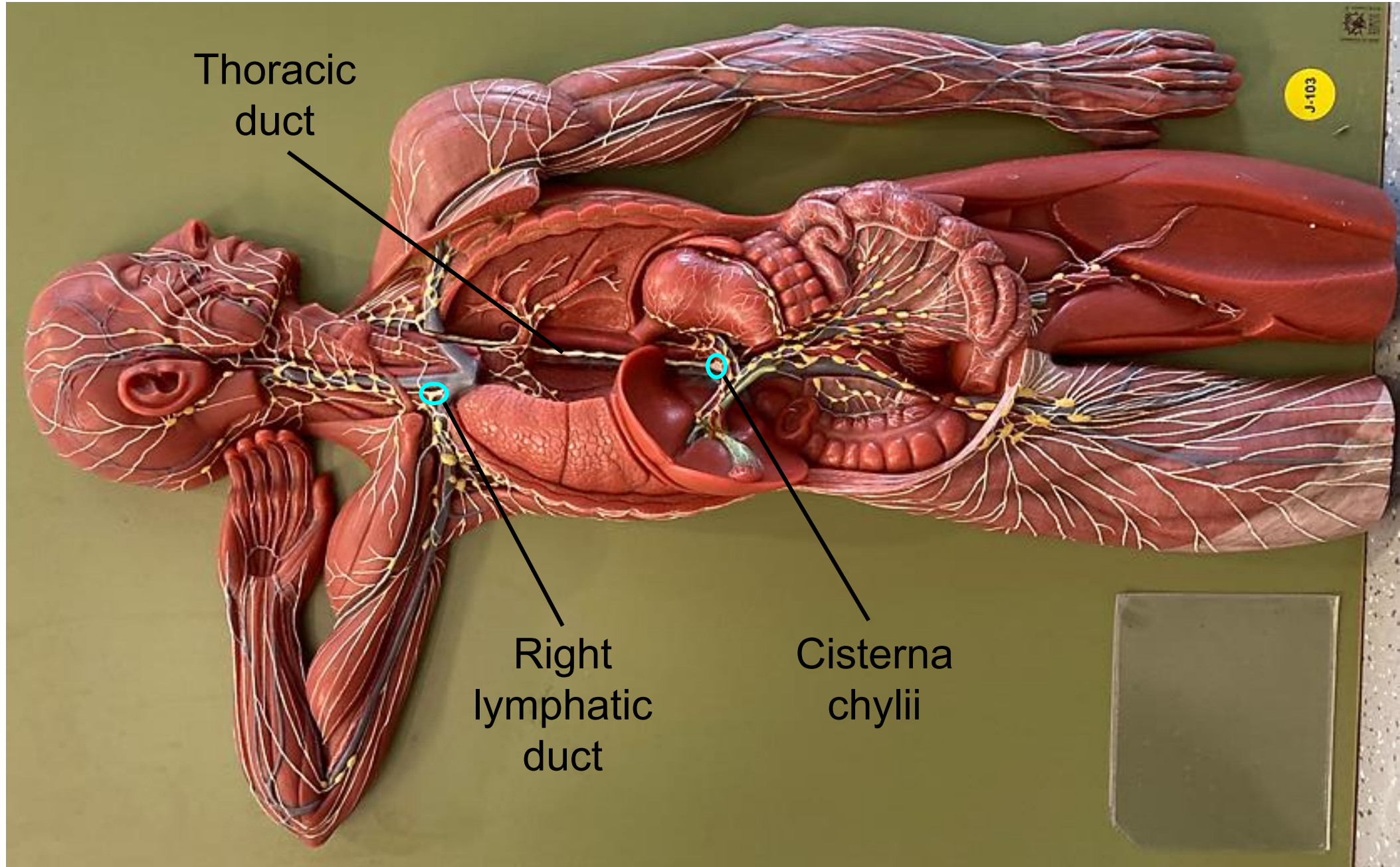
Right lymphatic
duct



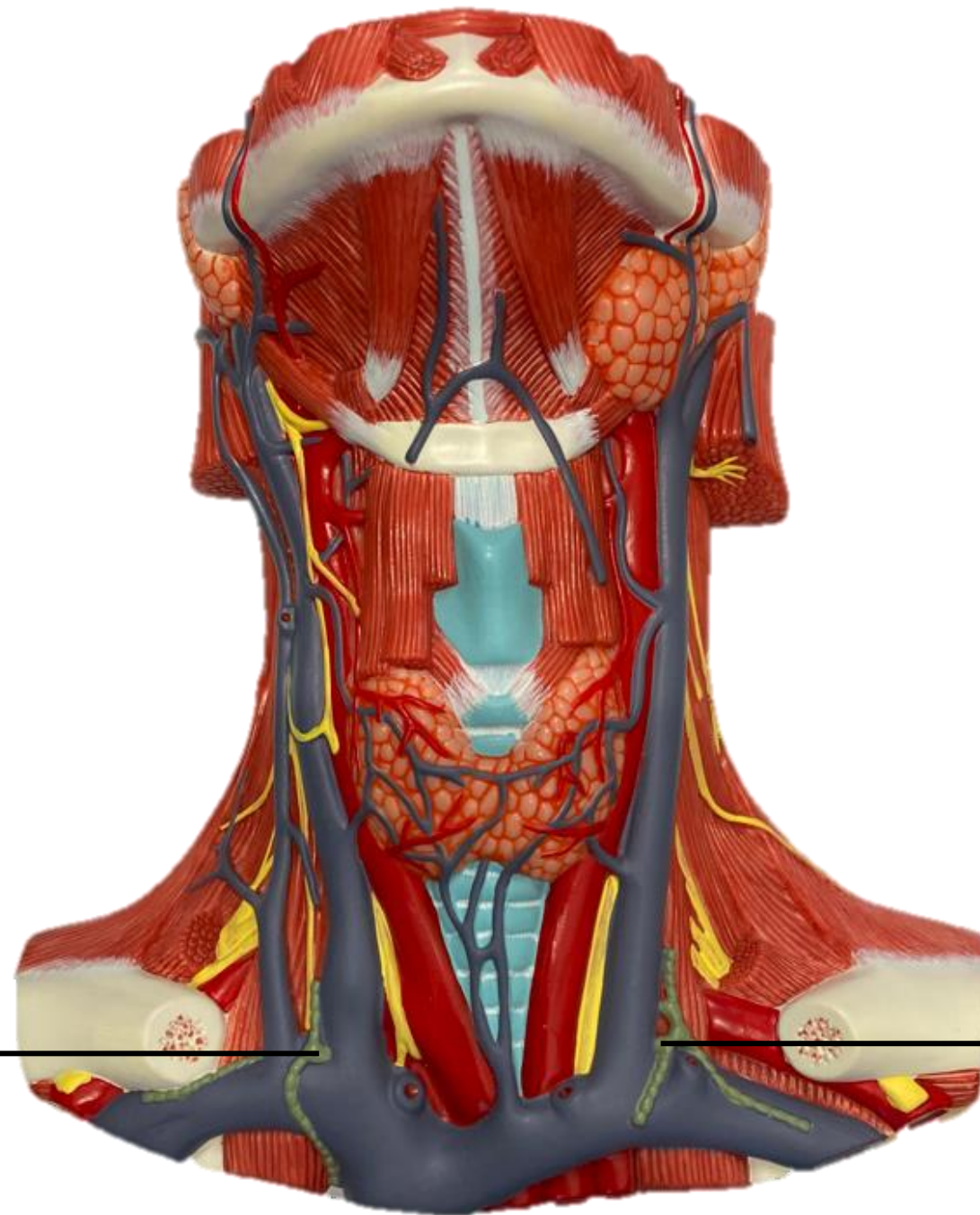

Thoracic duct

Cervical lymph
nodes

Axillary lymph
nodes

Inguinal lymph
nodes

Lymphatic vessels



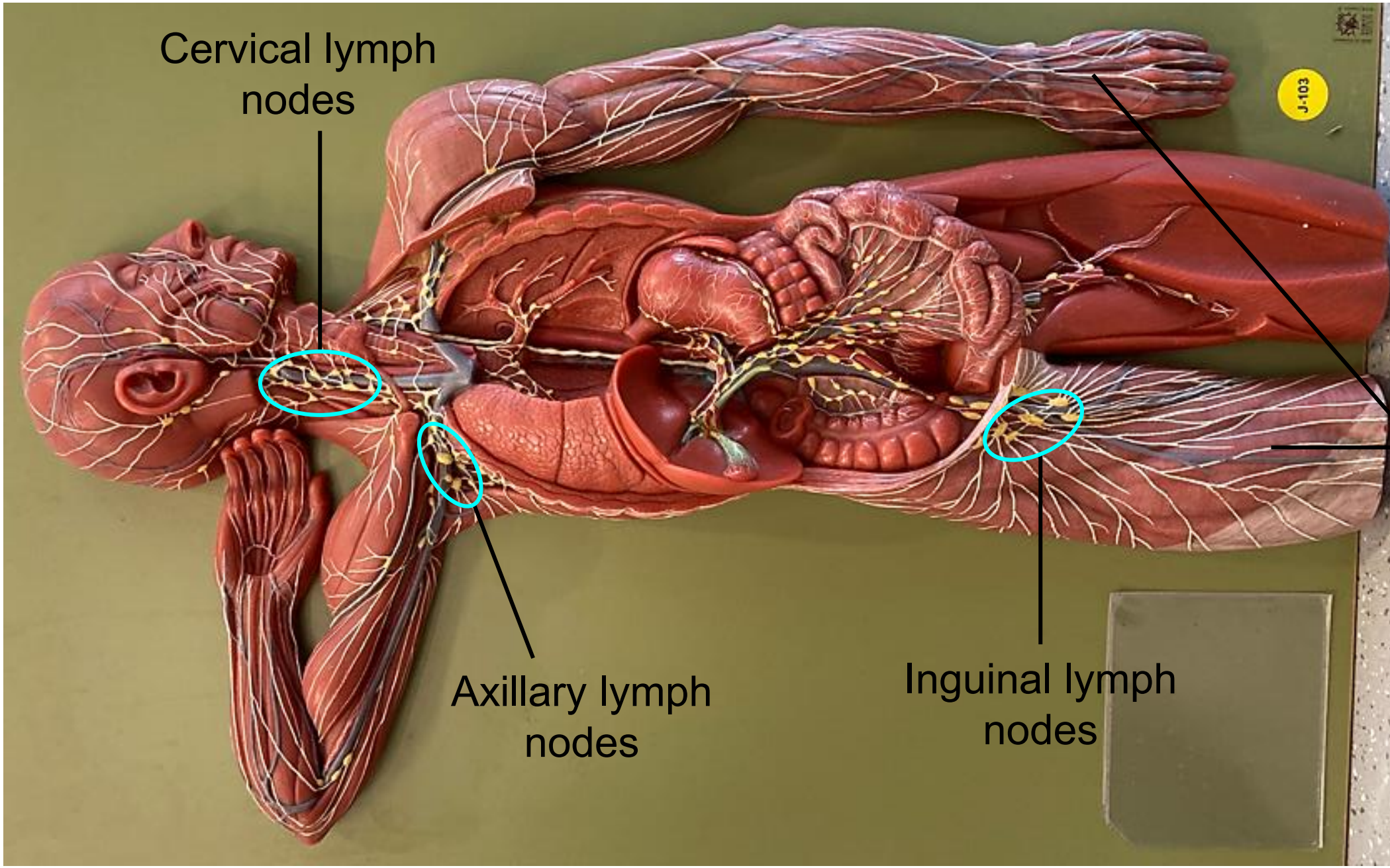

Thymus gland





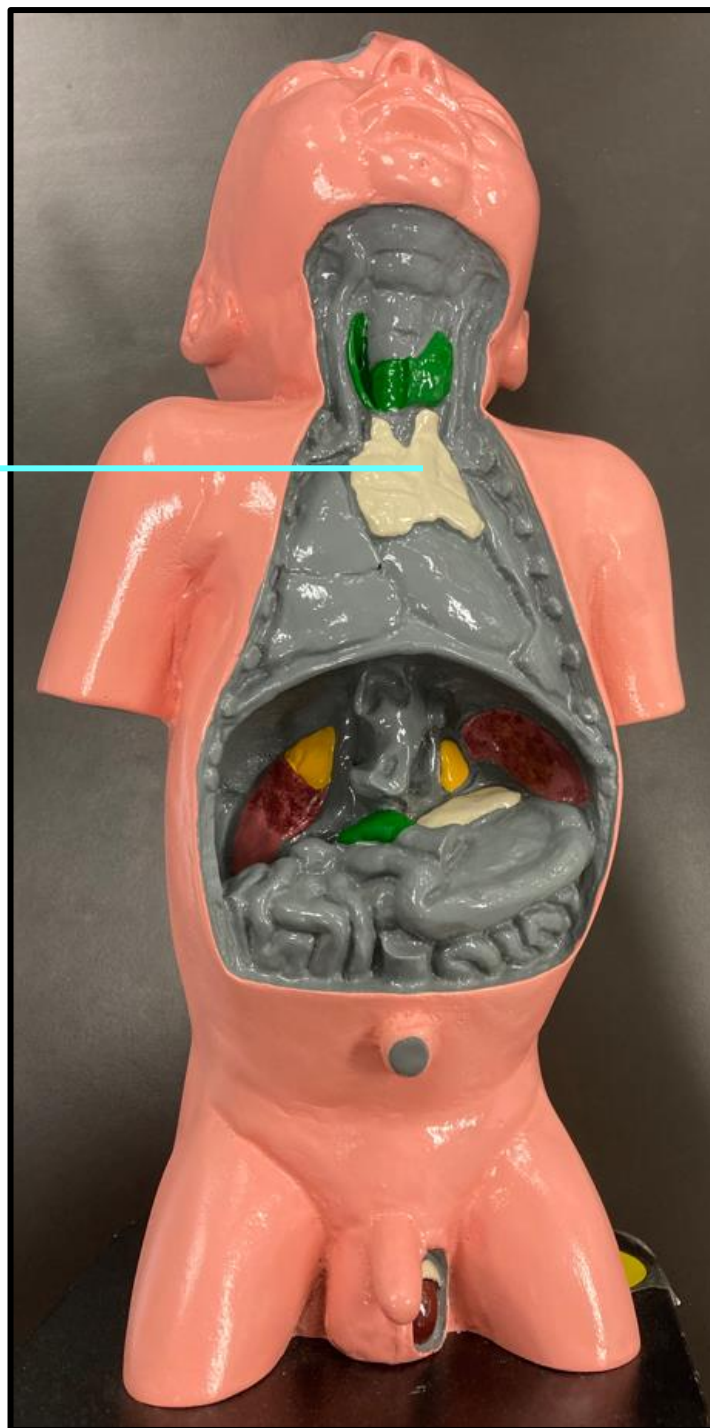

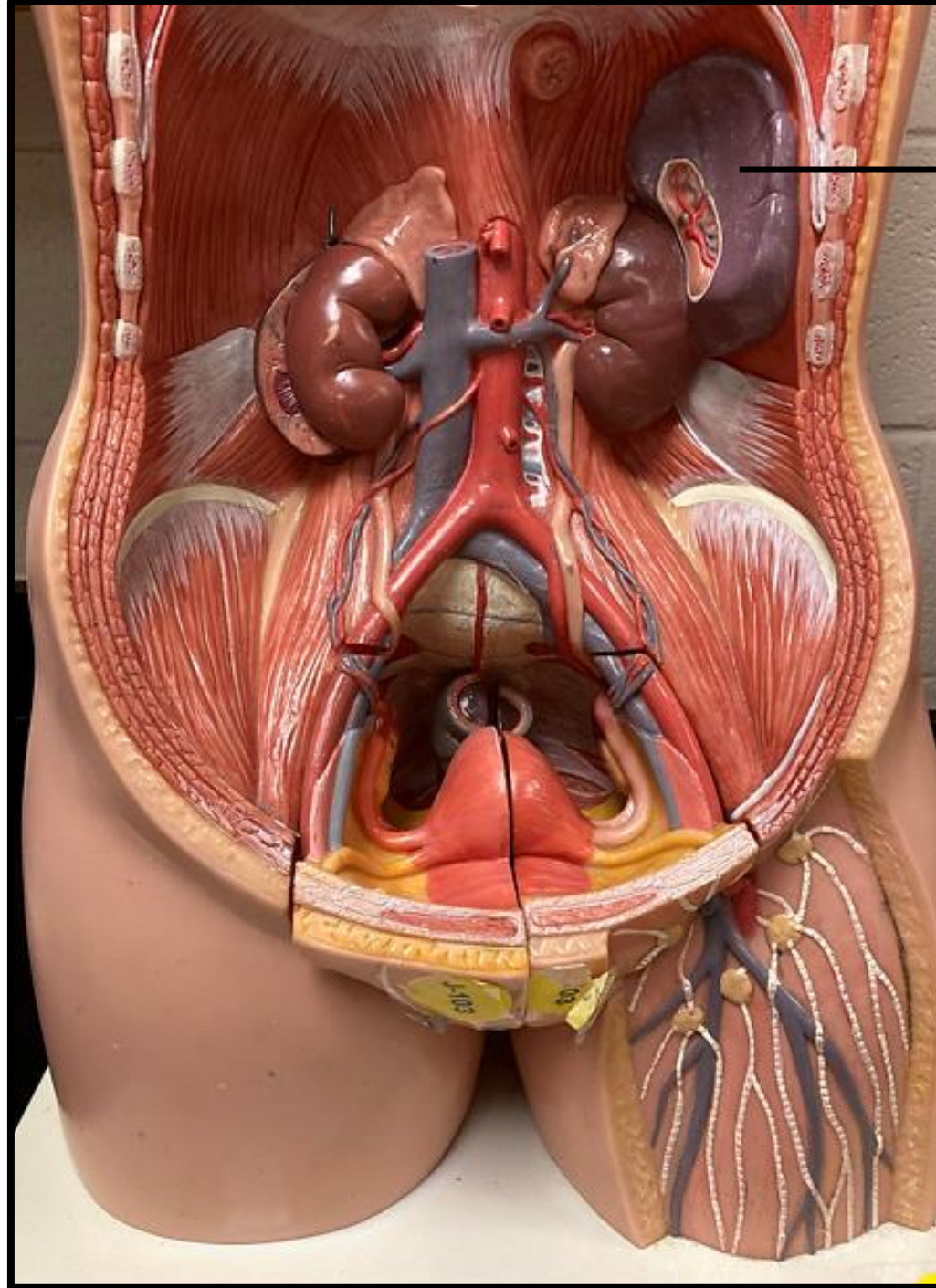

Spleen